Histopathological and Immunohistochemical Changes Induced by BisphenolA in Reproductive Tissues of Female Rat

Alazzouni A. S.*, Hassan B. N.*, Al Jalaud N. A.**

*Department of Zoology, Faculty of Science, Helwan University **Department of Biology, Faculty of Science, University of Dammam, Saudi Arabia

ABSTRACT

Background: Bisphenol A (BPA) is an environmental chemical that has beenwidely used in the manufacture of polycarbonate plastics and poxy resins for many years. Due to its major applications in the production of plastic food or beverage containers and the coating of food cans, people of different ages are inevitably exposed to BPA in daily life. It is a contaminant with increasing exposure to it and exerts both toxic and estrogenic effects on mammalian cells. Aim of the work: the present study was designated to evaluate the histopathological and immunohistochemical effect of BPA on the histoarchitecture of pituitary ,adrenal,ovarian and uterine axis of female albino rats and the ameliorative effect of antiestrogen drug and stem enhance Experimental model and methods: 20 female albino rats weighing 100 - 120 g. were kept under observation for about 15 days before the onset of the experiment for adaptation, then the rats were classified into 4 groups 5 rats for each, the first group was left without any treatment for 30 days as negative control group, the second group was administered with 20 mg/kg.bw of BPA for 15 consecutive days as positive control, the **third group** administered with 20 mg/kg.bw of BPA for 15 consecutive days and then treated withantiestrogen drug as 0.1 mg/100gm.bw for 15 day, the **fourth group** administered with the same dose for the same period and the treated with stem enhance (4.5 mg/100.bw) for 15 days.All rats are scarified and organs were histologically examined after processing

Results:the results showed thatPA has a histopathological effects on vital organs (pituitary, adrenal,ovary,oviduct and uterus) even for a short period with minimal ameliorative effect of antiestrogen drug and stem enhance.

Keywords :bisphenol A – xenoestrogen – antiestrogen – stem enhance.

INTRODUCTION

Bisphenol A. could be polymerized to make polycarbonate plastic, a miraculous cheap product that is lightweight, transparent, colorable, resistant to impact, heat, and chemicals, inalterable with time, and easy to mold and thermoform. BPA rapidly became one of the most produced and used chemicals worldwide, even though it was a recognized estrogen⁽¹⁾Eladak synthetic et al..2015. Exposure to BPA is almost universal: most people have measurable amounts of BPA in both urine and serum⁽²⁾Mileva et al.,2014. BPA is composed of two phenol groups which have structural homology with b-estradiol, it is suspected that it mimics estrogenic actions ⁽³⁾ Baba et al., 2009. BPA is capable of inducing toxic effect on nonreproductive vital organs; several studies in the literature have reported absorption of large amounts of BPA through skin which has been shown to cause extensive damage to the liver and kidney in humans⁽⁴⁾Eid et al..2015.

Antiestrogen drugs classified into aromatase inhibitors such as aminoglutethimide,

anastrozole, exemestane, and selective estrogen receptor modulators likeraloxifene, tamoxifen⁽⁵⁾

Lonning *et al* .,2004.Stem Cell Enhancers acilitate and trigger the mobilization of bone marrow stem cells to the injured tissue needs for repairing⁽⁶⁾Drapeau *et al.*,2009.

Aim of the work:The present study was designed to investigate the effect of antiestrogenic drug and stem enhancer on female rat exposed to BPA.

MATERIALS AND METHODS

Twenty female albino rats of Sprague Dawely strain, weighing around 100-120g, at the age of 6-8 weeks were purchased from Theodore Bilharz Research Institute, Giza, Egypt. They were kept under observation for about 15 days before the onset of the experiment for adaptation.

Experimental design:

Experimental animals were divided into four groups(five/Each) as follows:

• **Group I (Control group)**: Normal young female rats (without any treatment) for 30 days.

Received: 01/01/2016 Accepted: 15/01/2016 • **Group II** (**Bisphinol-A group**): young female rats were orally administered with 20mg BPA /kg b.wt/day for 15 days.

• **Group III** (**Bisphinol-A group**): young female rats were orally administered with 20mg BPA /kg b.wt/day for 15 days and then administered orally with anti-estrogen (Nolvadex)

(0.1mg/100g/day) for 15 days.

• **Group IV (Treated group)**: Rats orally received BPA daily for 15 days andorally supplied with stem enhance

(4.9mg/100g/day)only for other15 days.

The drugs and dosage:

Bisphenol A:

The drugs used in this work were **Bisphenol A** (**BPA**) (2,2 Bis-4- hydroxyl phenyl propane) suspended in water and orally administered to animals. The dose of BPA was calculated according to⁽⁷⁾ (**Takahashi and Oishi 2003**). Anti estrogen drug:

Tamoxifen is a non-steroidal, triphenylenebased drug displays a complex spectrum of estrogen antagonist. Drug purchased as 30 tablets of 20 mg each for dosing from Astra Zeneca Co.

Stem enhance :Drug purchased as dietary supplements 60 capsules of 500mg each for dosing from stem tech. health science,Inc.

Histological and immunohistoshemical techniques

Adult female rats in Diestrus cycle were sacrificed and the organs were excised for histological and immunohistochemical observations. The excised organs were fixed in Bouan's solution for about 24 hours, washed in 70% alcohol, dehydrated in ascending grades of ethyl alcohol, cleared in xylene and impregnated in parablast for blocking. Serial sections of 5 μ m thick were prepared and stained with Hematoxylin and Eosin.

For immunohistochemical observations fivemicron sections of uterus, ovary, oviduct and adrenal gland fixed in Bouan's fixative, immunostained using anti-primary antibody (Labvision, Neomarkers, USA) for 90 minutes. This was followed by the antiestrogen secondary antibody to the excised organs using the immunoperoxidase technique (Vectastain ABC kit; Vector Laboratories, Burlingame, CA).

ESULTS Uterus Control uterus showing normal endometrium with uterine glands lined with simple cuboidal epithelial cells (fig.1A). An intensive immunohistochemical reaction for antiestrogen receptors is observed in the uterine glands (fig.6A). **BPA** treated showed group hypertrophied glands and cells showed hyperplasia.(fig.1B).Faint immunohistochemical reaction for antiestrogen receptors is observed in the uterine glands (fig.6B). BPA and stem enhance treated rats showing hypertrophied cells of uterine gland (fig.1C).strong positive immunohistochemical reaction for antiestrogen receptors is observed in the uterine glands (fig.6C)

BPA and anti estrogen drug treated rats showing uterine glands with hypertrophy and hyperplasia. (**fig.1D**). strong positive immunohistochemical reaction for anti estrogen receptors is observed in the uterine glands (**fig.6D**).

Ovary

Control ovary showing normal ovarian follicles including primary and tertiary follicles ,also graffian follicle presents with centrally located oocyte .(fig.2A) and strong positive immunohistochemical reaction for antiestrogen receptor is observed in ovarian stroma (Fig 8A) BPA treated ovary showed many degenerated and atretic follicles in the ovarian stroma. (fig.2B) weak and positive immunohistochemical reaction for antiestrogen

receptor is observed in ovarian stroma (**Fig 8B**) BPA and stem enhance treated rats showing a marked improvement in the ovarian tissue including normal follicles and well organized graffian follicle with oocyte (**fig.2c**) and weak positive immunohistochemical reaction for antiestrogen receptor is observed in ovarian stroma (**Fig 8C**)

BPA and anti estrogen drug treated rats showing no improvement as many atretic and degenerated follicles were seen (**fig.2D**) and negative immunohistochemical reaction for antiestrogen receptor is observed in ovarian stroma (**Fig 8D**)

Oviduct

Control oviduct stained with H&E showing normal ciliated gohert columnar epithelial cells. (**Fig.3A**). An intensive immunohistochemical reaction for anti estrogen receptors is observed in the oviduct lined epithelium (**fig.7A**). BisphenolA treated rats showing no hiatopathological changes.(**Fig.3B**) Faint immunohistochemical reaction for anti estrogen receptors is observed in the oviduct lined epithelium.(**fig.7B**) while ,Bisphenol A and stem enhance treated rats and bisphenol A and anti estrogen drug treated rats showing all normal histological picture. (**Fig.3C**), (**Fig.3D**). Also a strong immunohistochemical reaction for anti estrogen receptors is observed in the oviduct lined epithelium was observed in both bisphenol and stem enhance treated rats and bisphenol A and anti estrogen drug treated rats.(**fig.7C**),(**fig.7D**).

Adrenal gland

Control adrenal gland showing normal closely backed cells of granulosa layer with vesicular nucleus and intact cytoplasm .(**fig.4A**). BisphenolA treated rats showing pyknosis ,kareolysis in the nuclei of some granulosa cells with vacuolated cytoplasm (**fig.4B**). Bisphenol and stem enhancer treated rats showing normal adrenal granulosa layer (**fig.4C**). Bisphenol and anti estrogen drug treated rats showing granulosa layer cells with vacuolated cytoplasm and some pyknotic nuclei (**fig.4D**).

pituitary gland

control pituitary staining with H&E showing normal pars distalis zone (**fig.5A**). BPA treated group showed pyknosis in the nucleus of some cells of pars distalis zone (**fig.5B**). BisphenolA and stem enhancer treated rats showed no histopathological changes in pars distalis zone.(**fig.5C**). Bisphenol A and anti estrogen drug treated rats showing pituitary pars distalis zone with few pyknotic nuclei. (**fig.5D**)

DISCUSSION

BPA treated rats showed many histopathological and immunohistochemical changes represented in appearance of hypertrophied uterine glands many atretic ovarian follicles ,damaged cilia of epithelium lined oviduct and pyknosis of nucleus of some granulosa layer cells with vacuolated cytoplasm in adrenal glands. Also cells of the pituitary pars distalis zone showed some pyknotic nuclei. These findings are in agreement with^{(8),(9)}Boshra and Moustafa, 2011; Verma and Sangai, 2009 who reported that BPA causes cell infiltration and necrosis. Also previous studies showed that treatment with bisphenol A leads to cell rupture and membrane damage of human erythrocytes which may be due to the oxidative stress^{(10),(11)}Hassan et al., 2012 ; Grattagliano et al., 1999 revealed that BPA caused marked oxidative impact by decreasing the activities of antioxidant enzyme.Nitric oxide (NO) is a highly diffusible free radical. According to¹⁰Hassan *et al.*, 2012. Levels of NO production increased after BPAexposure in the three different pubertal periods. It was demonstrated that, NO reacts with superoxide (O2__) to form peroxynitrite (ONOO_) a highly reactive free radical, therefore,NO causes increased nitrosative stress

Moreover, NO is a potent oxidant and nitrating agent is capable of attacking and modifying proteins, lipids, and DNA as well as depleting antioxidant defenses⁽¹¹⁾Grattagliano *et al.*, **1999.**

The present study showed that immunohistochemicalreaction for antiestrogen receptor antibody showing damaging in some estrogen receptors in uterus ovary and oviduct . BisphenolA as hormonal disruptor has a dramatic effect on the estrogen receptors in the reproductive organs⁽¹²⁾**Takayanagi** *et al.*, **2006** revealed that BPA had an impact as an endocrine disruptor even at low dosesand it binding to ER and affecting hormonal activity in many organs.

While normal estrogen receptor distribution was seen after treatment with anti estrogen drug and stem enhanceas the anti estrogen drug antagonize the action of estrogen in the tissue by blocking of the estrogen receptors⁽¹³⁾**Mouridsen** *et al.*, **2009** the slight improvement in the estrogen receptors after tamoxifen treatment.

In the present study immunohistochemical reaction of the ovary showed strong reaction with negative control and very weak reaction with BPA & PBA and stem enhance treated rats and BPA and antiestrogen drug treated rats. These results can be explained by the results of⁽¹⁴⁾Brieno-Enriquiez et al., 2011 who reported on a genetic bases the cytogenetic effect of BPA exposure in cultured human fetal oocyte. BPA-exposed oocytes showed lower viability in culture, a delay in meiotic progression and increased level of meiotic recombination. Also showed for the first time the gene expression of human fetal oocytes and gene expression of BPA-exposed oocytes; oocytes from ovaries exposed to PBA showed an upregulation of genes involved in DBS generation, signaling and repair as well as estrogen⁽¹⁵⁾ receptors.

⁽¹⁵⁾Seung Gee Lee *et al.*, 2013 reported that short term BPA-exposure in adult female rats induced E2 decreases are initially provoked by reduced pituitary gonadotropin or by follicle loss via granulosa cell apoptosis at earlier time both at 1 and 2 weeks. In our study the weak immunohistochemical reaction of BPA treated group and BPA and stem enhance may be due to apoptotic effect of BPA and which may be modulated by regeneration stem enhance while negative immunohistochemical reaction of antiestrogen receptors with BPA and antiestrogen drug explain the destructive effect of both on ovarian tissue which the result is in aggrement with⁽¹⁶⁾Boone and Tsang 1998 who reported that Caspase-3 has been implicated in ovarian follicular atresia and leuteal regression in the rat ovary

CONCLUSION

BPA has dramatic effect in the reproductive organs as a hormonal disruptor mimic the hormonal effect of external estradiol while the stem enhance improve the histopathological changes occurred by the action of BPA ,on contrast the anti estrogen drug increase the damaging effect on the reproductive organs including uterus ,ovary and not the oviduct which showed no histopathological changes.

REFERENCES

1- Eladak S, Grisin T, Moison G, Guerquin M, Tumba-Byn T, Pozzi-Gaudin S, Benachi A, Livera G, Rouiller-Fabre V, Habert R (2015): A new chapter in the bisphenol A story: bisphenol S and bisphenol F are not safe alternatives to this compound .J. Fertility and Sterility,103(1):11-21.

2- Mileva G, Baker SL, Konkle ATM &Bielajew C (2014): Bisphenol-A: Epigenetic reprogramming and effects on reproduction and behavior. Int. J. Environ. Res. Public Health, 11: 7537-7561.

3- Baba K, Okada K, Kinoshita T, Imaoka S (2009): Bisphenol A disrupts notch signaling by inhibiting Gamma-Secretase activity and causes eye dysplasia of Xenopuslaevis. J. Toxicol Sci., 108(2): 344–355.

4- Eid J I, Eissa S M, El-Ghor AA (2015): Bisphenol A induces oxidative stress and DNA damage in hepatic tissue of female rat offspring. J. The Journal of Basic & Applied Zoology,71:10-19.
5- Lonning PE (2004): Aromatase inhibitors in breast cancer. End Rel Cancer, 11: 179–189

6- Drapeau C, Ma H, YangZ, TangL, HoffmanR M and Schaeffer D J (2009): The Stem Cell Mobilizer Stem Enhance® Does Not Promote Tumor Growth in an Orthotopic Model of Human Breast Cancer. J. anticancer research, 29:443-448.

7- Takahashi O, and Oishi S (2003): Testicular toxicity of dietarily or parenterally administered

Bisphenol A in rats and mice Food- Chem. Toxicol.,41 (7):1035-44.

8- Boshra V, Moustafa AM (2011): Effect of preischemictreatmentwithfenofibrate, a peroxisome proliferator-activated receptoralphaligand, on hepatic ischemia-reperfusion injury in rats.J.Mol. Hist., 42, 113–122.

9- Verma RJ, Sangai NP (2009): The ameliorative effect of black teaextract and quercetin on bisphenol A -inducedcytotoxicity.j.ActaPol. Pharm., 66, 41–44.

10- Hassan ZK, Elobeid MA, Virk P, Omer SA, ElAmin M (2012): Bisphenol A induces hepatotoxicity through oxidative stress in rat model. J.Oxid. Med. Cell Longev.,24,1-6.

11- Grattagliano G, Vendemiale BH, Uterburg LA (1999): Reperfusion injury of the liver: role of mitochondria and protection by glutathione ester. J. Surg. Res., 86, pp. 2–8

12- Sayed-Ahmed MM, Aleisa AM, Al-Rejaie SS, Al-Yahya AA, Al-Shabanah OA (2010): Thymoquinone attenuates diethylnitrosamine induction of hepatic carcinogenesis through antioxidant signaling. j.Oxid. Med. Cell Longev., 3, pp. 254–261

13- Takayanagi S1,Tokunaga T, Liu X, Okada H, Matsushima A, Shimohigashi Y (2006): Endocrine disruptor bisphenol A strongly binds to human estrogen-related receptor gamma (ERRgamma) with high constitutive activity. J ToxicolLett. ,167(2):95-105.

14- Mouridsen H, Giobbie-Hurder A, Goldhirsch A, Thürlimann B, Paridaens R, Smith I, Mauriac L, Forbes JF, Price KN, Regan MM, Gelber RD, Coates AS BIG (2009): 1-98 Collaborative Group. Letrozole therapy alone or in sequence with tamoxifen in women with breast cancer. N. Engl. J. Med., 361:766–776.

15- Seung Gee Lee, Ji Young Kim, Jin-Yong Chung, Yoon-Jee Kim, Ji Eun park, Seunghoon Oh, Yong-Dal Yoon, Ki Soo Yoo, Young Hyun Yoo, and Jong-Min Kim (2013): Bisphenol A Exposure during adulthood Causes Augmentation of Follicular Atresia and Luteal Regression by Decreasing 17β -Estradiaol Synthesis via Down regulation of Aromatase in Rat Ovary, *Environ Health Perspect.*, 121:663-669.

16- Boone DL, Tsang BK (1998): Caspase-3 in the rat ovary ; localization and possible role in follicular atresia and leuteal regression . BiolReprod., 58:1533-1539.

17- Brieno-Enriquez MA, Reig-Viader R., Cabero L.,Toran N, Martinez F, Roig I, and Garcia Caldes M (2011): Gene expression is altered after bisphenol A exposure in human fetal oocytes in vitro . Molecular Human reproduction ,18 (4): 171-183.

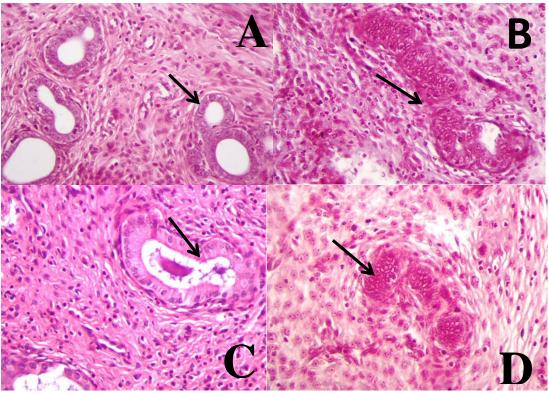

Fig.1 Photomicrographs of female rats uterus showing A:Control normal uterine glands. B: bisphenolA treated rats with uterine glands showing hyper trophy and hyperplasia. C :bisphenol and stem enhancer treated rats showing hypertrophied cells of uterine gland. D:bisphenol and anti estrogen drug treated rats showing uterine glands with hyperplasia (black arrow). H&E X400

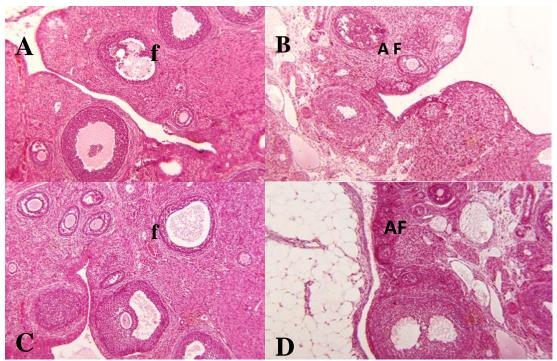

Fig.2 photomicrographs f female rats ovaries showing **A**:Control normal ovarian follicles (f). **B**: bisphenol treated rats with ovarian artistic follicle (**AF**). **C** :bisphenolA and stem enhancer treated rats showing normal ovarian follicles (f). **D**:bisphenol and anti estrogen drug treated rats showing ovarian follicles with atresia (**AF**). **H&E X400**

Histopathological and Immunohistochemical Changes...

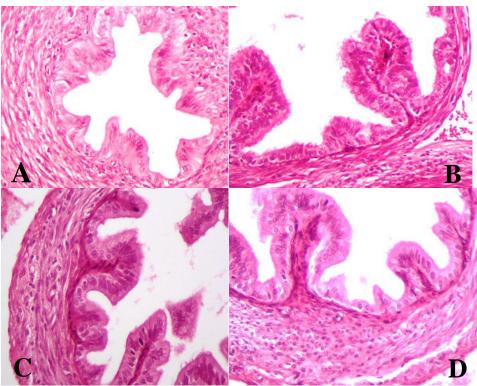

Fig.3 Photomicrographes of rats oviducts **A**:Control normal oviduct with ciliated cuboidal lined epithelial cells. **Also B**: bisphenolA treated rats showing no hiatopathological changes, **C** :bisphenolA and stem enhancer treated rats and **D**:bisphenolA and anti estrogen drug treated rats showing all normal histological picture. **H&E X400**

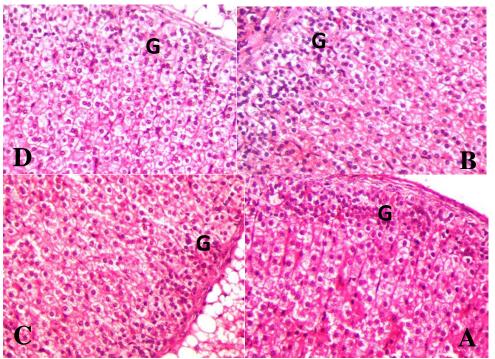

Fig.4 Photomicrographes of rats adrenal glands showing A:Control normal adrenal granulosa layer .B: bisphenolA treated rats showing pyknosis, kareolysis in the nucleus of some granulose cells with vacuolated cytoplasm .C :bisphenol and stem enhancer treated rats showing normal adrenal granulosa layer. D: bisphenol and anti estrogen drug treated rats showing granulosa layer cells with vacuolated cytoplasm and some pyknotic nuclei .H&E X400

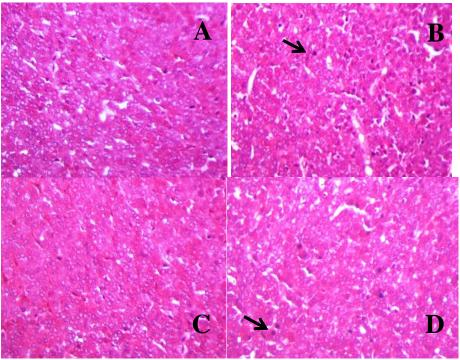

Fig.5 Photomicrographes of rats pituitary gland showing **A**: Control normal pituitary pars distalis zone **.B**: bisphenolA treated rats showing pituitary pars distalis zone with some pyknotic nuclei. **C** :bisphenolA and stem enhancer treated rats showing normal pituitary pars distalis zone. **D**:bisphenolA and anti estrogen drug treated rats showing pituitary pars distalis zone with few pyknotic nuclei (black arrow) H&E **X400**

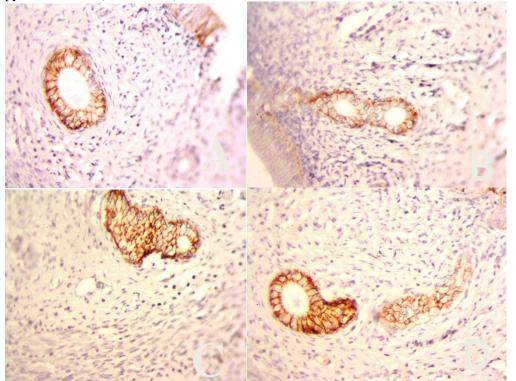

Fig.6 Photomicrographes of rats uterus showing **A**: Strong positive immunohistochemical reaction for control uterus.**B**: bisphenolA treated rats showing weak immunohistochemical reaction. **C** :bisphenol and stem enhancer and **D**:bisphenolA and antiestrogen drug treated rats showing strong positive immunohistochemical reaction . **Anti Est. receptor reaction x400**

Histopathological and Immunohistochemical Changes...

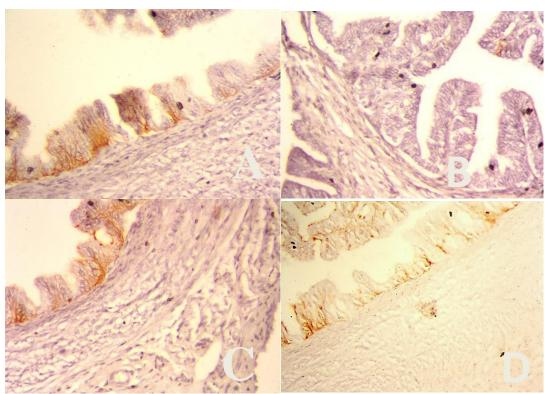

Fig.7 Photomicrographes of rats oviducts showing **A**:Strong positive immunohistochemical reaction for control oviduct .**B**: bisphenolA treated rats showing weak immunohistochemical reaction. **C** : bisphenolA and stem enhancer and **D**:bisphenolA and anti estrogen drug treated rats showing strong positive immunohistochemical reaction .

Anti Est. receptor reaction x400

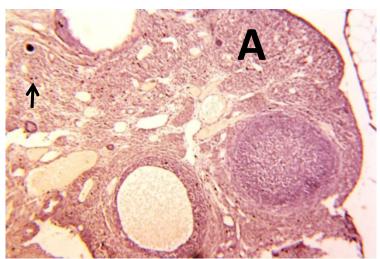

Fig 8A. A photomicrograph of female rat ovary showing A:Strong positive immunohistochemical reaction for control ovary (black arrow). **Anti Est. receptor reaction x100**

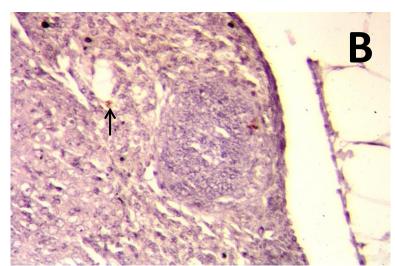

Fig. 8B. Photomicrographe of rat ovary showing weak positive immunohistochemical reaction for BisphenolA treated rats. Anti Est. receptor reaction x100

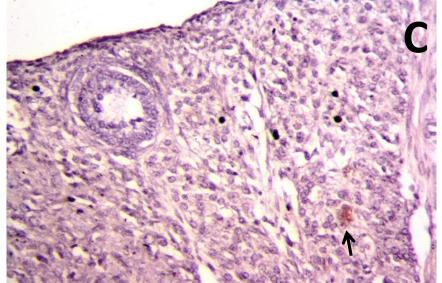

Fig. 8C. photomicrograph of female rat ovary showing weak positive immunohistochemical reaction for BisphenolA and stem enhancer . Anti Est. receptor reaction x100

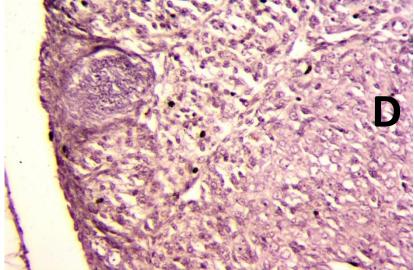

Fig 8D. Photomicrograph of female rat ovary showing **negative** immunohistochemical reaction for BisphenolA and anti estrogen drug treated rats . Anti Est. receptor reaction x100